

Dermatofibroma: Signs, Causes, & Therapy There was no background of preceding trauma or insect bite in the location of the sore. Our testimonial is constricted by the restricted literature on DFs. Additionally, the difference between various histologic versions remains difficult due to overlapping functions and the absence of a generally accepted category system. Furthermore, while a lot of cases of DFs are benign, uncommon situations of locally aggressive or recurring lesions necessitate additional examination to figure out optimum monitoring approaches. We do not recognize why people expand dermatofibromas, although it has been confirmed that they are not hereditary. Some might be triggered by insect bites or various other tiny injuries. The slow-growing bumps form when a hair follicle or oil gland is blocked or harmed. Many skin cysts are benign (not cancer) and won't need therapy unless they harm, leakage, or trouble you. But it's finest to have a physician inspect them to rule out a much more severe condition, specifically if they obtain red, painful, or swollen. Hemosiderotic DF (additionally known as sclerosing hemangioma) postures a diagnostic challenge because of its similarity to vascular lumps or melanomas on dermatoscopy.

Rsvp For Eye Treatments In-person Lunch & Discover

- However, this might vary, from having a brown to white pigmentary network.
- His team is likewise really supportive, well-informed, and comprehending whenever we have needed assistance.Dr.
- While you need to not panic, you additionally should not disregard worrying indications.

A professional dermatologist can usually diagnose a dermatofibroma scientifically, in some cases with dermoscopy. If there's any uncertainty, a biopsy might be advised to confirm what it is before (or as component of) removal. If you have actually searched for dermatofibroma elimination lotion, you'll have seen products claiming to "dissolve" the bump, "damage down mark tissue," or "remove fibromas naturally". However, since they can often resemble other skin conditions, it's important to have any type of brand-new or altering skin growths evaluated by a skin doctor. They are in some cases attributed to minor trauma including insect attacks, shots, or a rose thorn injury, but not constantly. Several dermatofibromas can establish in individuals with modified resistance such as HIV, immunosuppression, or autoimmune problems. They are caused by a build-up of coarse tissue and are not generally unsafe or agonizing, however some individuals might pick to have them removed for aesthetic reasons.

Post-treatment Treatment

Our professional skin doctors offer thoughtful, thorough look after all your medical, medical, and cosmetic skin-related needs in the south eastern Virginia location. Dr. Hudson is among the very best, most kind medical professionals I have ever before satisfied! He clarifies points extremely well, exceptionally experienced, and easy to talk with.

What type of physician eliminates dermatofibromas?

Recurrence is unusual when treated by an experienced dermatologist. Full excision or proper laser ablation commonly removes the lesion entirely.

Difference Between Wart And Skin Tag



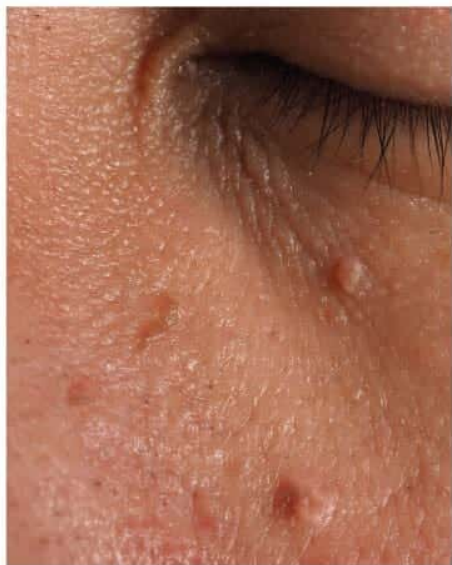

Wart

Warts are small and hard skin growths that occur on the skin.



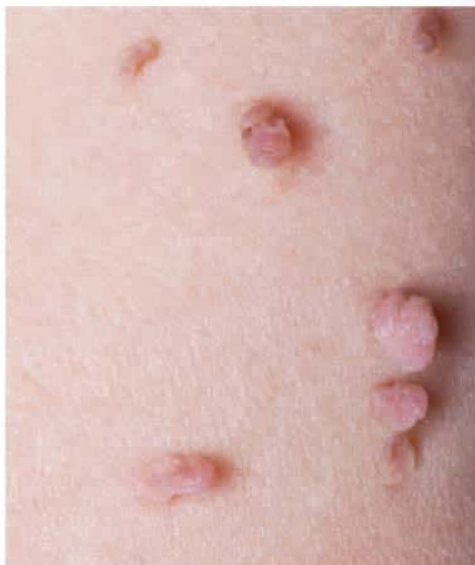

Skin Tag

Skin tags are brown, soft, small balloon-like skin growth.

Certain medicines, consisting of antiretroviral agents utilized to deal with HIV, might likewise add to the growth of these lesions. Dermatofibromas typically do not vanish by themselves. They have a tendency to linger for several years and may even last a life time. However, they normally do not trigger any type of health issue and frequently don't [Check out this site](#) call for therapy unless they're troublesome. Periodically a skin biopsy will be executed if your doctor has any doubt regarding the diagnosis. Similar to any kind of medical treatment, it is essential to consider the benefits in addition to risks such as scarring. An examination with your doctor can aid you to make a decision whether to eliminate a dermatofibroma.

