

Dermatofibroma Medical Diagnosis And Differential Medical Diagnosis Nevertheless, shaving just squashes the component of the blemish that you can see on the skin's surface area. Because the part of the tumor much deeper under the skin continues to be, the blemish might at some point grow back in time. If you squeeze the sides of the sore, it will certainly dimple inward in the center. Remain on top of latest health and wellness news from Harvard Medical School. Truth cause is unidentified, though it is thought to be a response to a small injury sometimes. This is especially pertinent on the legs, where some people are a lot more prone to obvious scarring or pigment adjustment after treatments. Individuals usually want an easy answer to dermatofibroma triggers, but the reality [Wart removal with Cryopen](#) is a lot more nuanced. You may additionally get blisters, sores, and itchy or tender skin. To treat it, wash with a clean towel and anti-bacterial soap. Atopic dermatitis, or dermatitis, in some cases causes small, itchy bumps that might exude liquid.

Fill In Your Details And Our Professional Group Will Call You To Confirm Your Rsvp

His bedside fashion is matched with his clinical expertise and treatment. I simply checked out several of the prior reviews, and I go to a loss for words exactly how I can include anything more. The care I got was unparalleled in my decades of interacting with medical doctors. We give a data source of explanations from genuine physicians on a variety of clinical subjects.

Fill In Your Information And Our Professional Group Will Certainly Contact You To Set Up Your Therapy

- Dermatofibromas are benign and position no serious health threats.
- That's why numerous topical items just do not do what they claim.
- Dermatofibromas are normally located in young to midlife grownups, those in their twenties and thirties.
- Usually, only one will certainly show up on the body, while it is possible to have numerous.

Dermoscopy and recognition of one-of-a-kind histological markers are valuable tools in this process. Additionally, the testimonial will certainly include a study that highlights a rare variant of DF. In February 2024, the terms "dermatofibroma" "coarse histiocytoma" "typical coarse histiocytoma" and "shallow benign coarse histiocytomas" were used in a PubMed literature search. Three independent customers selected pertinent short articles, guaranteeing a comprehensive evaluation of the existing literature. A dermatofibroma is a round, brown to purple development commonly discovered on the arms and legs. Dermatofibromas consist of scar-like tissue and seem like difficult lumps in the skin. Dr. Thomas is a Professional Skin doctor with specialties generally dermatology, skin cancer cells, and progressed dermatologic treatments. He additionally previously held a substantive consultant duty at Person's and St Thomas' NHS Structure Trust and is part of the Skin Tumor Unit at St John's Institute of Dermatology. You'll be evaluated by a Specialist Skin doctor, who combines clinical dermatology know-how with a cautious technique to step-by-step outcomes, especially for noticeable or cosmetically delicate locations. Cryotherapy can in some cases squash a sore or reduce colour, yet results differ, and it may not remove the deeper coarse part. If you want one of the most trustworthy "this is gone" alternative, excision is normally the gold criterion. Our professional skin doctors provide thoughtful, thorough care for all your clinical, medical, and cosmetic dermatological requirements in the south eastern Virginia area. Dr. Hudson is one of the best, most kind physicians I have actually ever before met! He discusses things exceptionally well, incredibly educated, and very easy to talk with.

What autoimmune disease creates dermatofibroma?

Several dermatofibromas can be related to several systemic problems including physiologic changes of maternity [12], chromosomal abnormalities such as Down disorder [11], metabolic disruptions such as hypertriglyceridemia [18], hematologic malignancies [4, 36], immunodeficiencies such as HIV [5], and ...

If You Have Any Benign Lesions, A Reference From A Medical Professional Is Not Needed For Evaluation Contact Us Today

A dermatofibroma is safe and seldom triggers any symptoms. If it is a hassle or triggering concern, the lesion can be eliminated operatively. Reappearance prevails as the lesion commonly extends beyond the medical margin. In many cases, a Dermatofibroma does not require therapy as it is harmless. Nonetheless, if it's triggering discomfort, discomfort, or you do not like the way it looks, therapy alternatives are available. When mild stress is put on squeeze up the overlying skin from the sides, the skin classically dimples or reveals a depression. Unlike a mole, nonetheless, when a dermatofibroma is squeezed, it dimples considering that it is linked to the skin underneath. When a mole is pinched, it becomes more elevated from the skin surface area. DF and its variations exhibit a wide series of histopathological and professional looks.



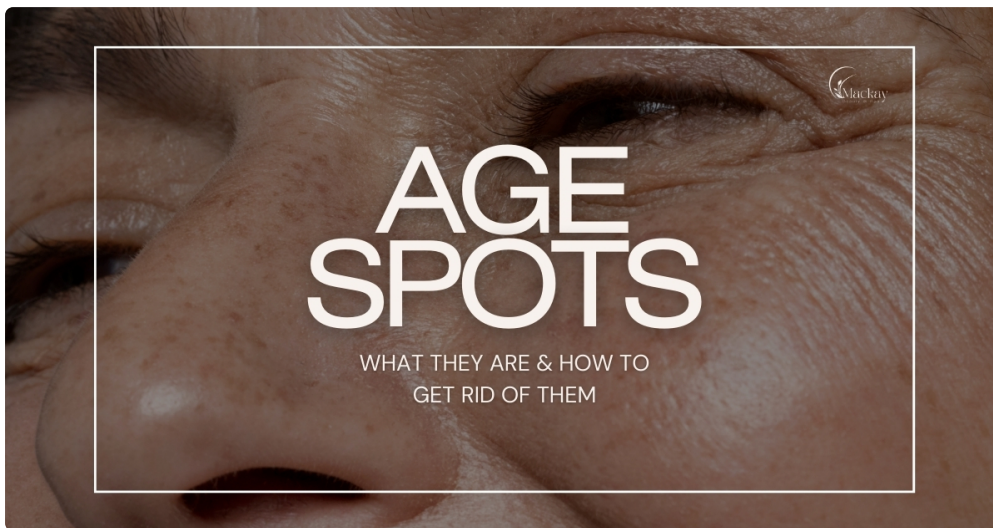

Things to note when monitoring those moles

What does cancerous mole look like?



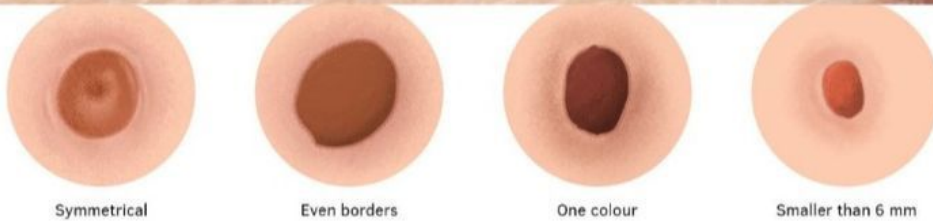

Features of melanoma



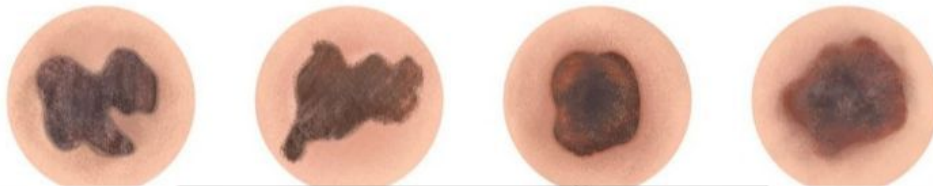

A Asymmetry **B** Border **C** Color **D** Diameter **E** Evolving

NORMAL



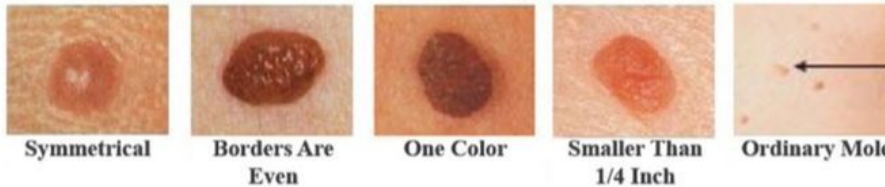

MELANOMA

