



Seborrheic Keratosis Symptoms And Therapy Skin These procedures are usually fast and done in a physician's office. The exact cause of seborrheic keratosis is not fully comprehended, yet numerous elements are known to contribute. In the vast bulk of instances, seborrheic keratosis is not cancer and does not develop into cancer. Variations consist of the stucco seborrheic keratosis and dermatosis papulosa nigra (DPN). Although detected clinically, mimickers of SKs are popular with cancer malignancy being one of the most worrying. Treatment of SKs is primarily step-by-step with new therapies in advancement. Seborrheic keratosis is an usual skin disease characterized by the existence of raised bumps with a waxy or scaly structure. These bumps, additionally known as seborrheic keratosis lesions or simply seborrheic keratoses, can differ in dimension from small to several centimeters in size. They are normally rounded or oval, much less than an inch in diameter, have a waxy or wart-like look, and look like either solitary areas or in collections. Tinea versicolor is an usual skin condition triggered by an overgrowth of yeast on the skin's surface area. The yeast normally reside in the pores of the skin and thrive in oily areas such as the neck, upper chest, and back. Seborrheic dermatitis is a typical skin problem that can be quickly dealt with. Creating a red, flaky, itchy rash, this condition most commonly develops on the scalp, sides of the nose, brows, ears, eyelids, and middle of the chest.

Am I In Jeopardy For Seborrheic Keratosis?

Elimination approaches consist of cryotherapy, shave biopsy, curettage, and cautery. One of the vital aspects to keep in mind about seborrheic keratoses is that they are entirely benign and do not have the possible to develop into malignant lumps. This ought to offer confidence to those that might be worried regarding the lasting ramifications of these developments. Unlike various other types of skin lesions, such as cancer malignancy or basic cell cancer, seborrheic keratoses do not have malignant qualities. Among the alternatives for treating seborrheic keratosis sores is cryotherapy, which entails freezing the damaged area with liquid nitrogen. This cold procedure destroys the excess skin cells and allows much healthier skin to expand in its area.

What occurs if seborrheic keratosis is left without treatment?

Seborrheic keratoses are safe and not contagious. They do not require therapy, however you may choose to have them removed if they become irritated by apparel or you do not like how they look.



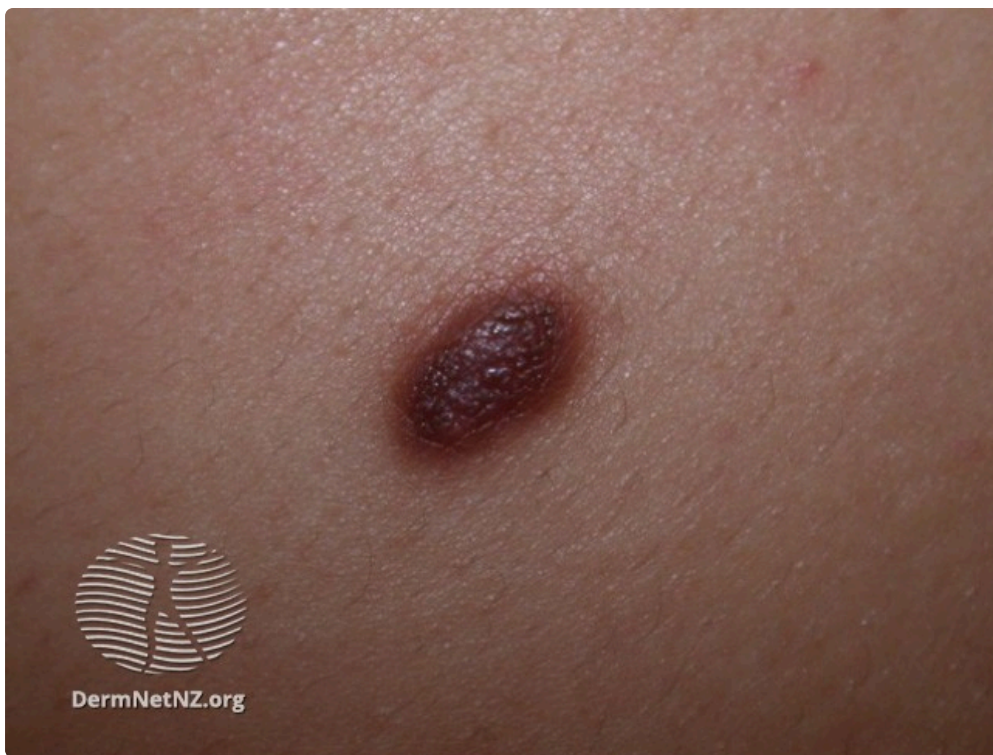

What Triggers Seborrheic Keratoses?

You might have simply a solitary seborrheic keratosis or several of them. The developments might look wart-like or appear like declines of candle light wax on your skin. They are available in numerous shades, ranging from black to brownish to white. No, seborrheic keratosis is not associated with skin cancer. However, because they can sometimes appear like cancerous lesions, it is very important to have any type of brand-new or transforming developments examined by a [Visit this page](#) dermatology carrier. Age likewise plays a considerable role in the incident of seborrheic keratosis sores. It is more typically observed in older people, especially those over the age of 40 or 50. As we age, our skin undergoes various changes, including a boost in the manufacturing of keratinocytes-- the cells in charge of developing the outer layer of our skin. Although they might be big and grow swiftly, they are benign. They are not brought on by sun damages so can be found on locations that are also typically covered by garments. At first, they look like somewhat raised, light brown areas and develop right into darker, thicker sores with harsh, warty surfaces. Seborrheic keratosis might appear extreme, however these skin growths are safe. They're additionally very usual, impacting most people at least as soon as in their lifetime.

- Seborrheic keratosis is a skin development that can look like a wart or mole.
- Initially, they appear as a little raised, brown places and develop into darker, thicker sores with rough, warty surfaces.
- While SKs can look like these sores, there are distinctions that assist skin specialists differentiate seborrheic keratoses from other lesions.
- In some cases, multiple seborrheic keratoses appearing unexpectedly can signal a hidden clinical problem.

Seborrheic Dermatitis

They think it could happen for a variety of reasons. They conceal in dark areas near to where humans sleep and normally creep out to feed while people are fast asleep. Call Dermatology & Advanced Skin Care today or routine an appointment online for more information. Whether you need continuous treatment or want to improve your look, we can assist.